PAAJ

#### Check for updates

Letter to the editors | Volume 45, Article 137, 20 Jul 2023 | 10.11604/pamj.2023.45.137.40573 Oral manifestations of monkeypox and potential tools for their management

Cinzia Casu, Martina Salvatorina Murgia, Germano Orrù

**Corresponding author:** Martina Salvatorina Murgia, Department of Surgical Science, Oral Biotechnology Laboratory, University of Cagliari, Cagliari, Italy

Received: 26 May 2023 - Accepted: 28 Jun 2023 - Published: 20 Jul 2023

Domain: Oral and Maxillofacial Pathology, Stomatology

Keywords: Monkeypox, photodynamic therapy, oral pathology

<sup>©</sup>Cinzia Casu et al. Pan African Medical Journal (ISSN: 1937-8688). This is an Open Access article distributed under the terms of the Creative Commons Attribution International 4.0 License (https://creativecommons.org/licenses/by/4.0/), which permits unrestricted use, distribution, and reproduction in any medium, provided the original work is properly cited.

*Cite this article: Cinzia Casu et al. Oral manifestations of monkeypox and potential tools for their management. Pan African Medical Journal. 2023;45:137.* [*doi:* 10.11604/pamj.2023.45.137.40573]

Available online at: https://www.panafrican-med-journal.com/content/article/45/137/full

A

PDF in process

Home | Volume 45 | Article number 137

## Letter to the editors 8

Oral manifestations of monkeypox and potential tools for their management



### Oral manifestations of monkeypox and potential tools for their management Cinzia Casu<sup>1,2</sup>, Martina Salvatorina Murgia<sup>2,&</sup>, Germano Orrù<sup>2</sup>

<sup>1</sup>Innovation Sciences and Technologies, University of Cagliari, Cagliari, Italy, <sup>2</sup>Department of Surgical Science, Oral Biotechnology Laboratory, University of Cagliari, Cagliari, Italy

#### <sup>&</sup>Corresponding author

Martina Salvatorina Murgia, Department of Surgical Science, Oral Biotechnology Laboratory, University of Cagliari, Cagliari, Italy

# To the editors of the Pan African Medical Journal

Since May 2022, cases of monkeypox have been reported in around 70 countries where the disease is not endemic. The World Health Organization (WHO) has declared the 2022 monkeypox outbreak a Public Health Emergency of International Concern. The monkey poxvirus, like that of smallpox, is a member of the Orthopoxvirus group. There are two distinct strains (or clades, i.e., groups of similar microorganisms that are descended from a common ancestor) of monkeypox: the West African strain and the Congo Basin strain [1]. Particularly, all cases associated with the 2022 global outbreak are caused by the West African strain. Despite the name, nonhuman primates are not a reservoir for the virus. Although the reservoir is unknown, the main candidates are small rodents (eg, squirrels) of African rainforests, mainly in western and central Africa [1]. Dentists and oral pathologists should be aware of the clinical manifestations of the new monkeypox virus. Even if this last is transmitted through large respiratory droplets and typically requires prolonged close contact (in contrast to the current SARS-CoV-2 infection), the possibility of transmission through saliva splashes during dental procedures is concrete [2]. It has also been documented by a recent work on the new health emergency, which in 43% affects the oral cavity (25%) and the perioral region in general [3]. In many cases, oral lesions may precede skin rash, fever, lymphadenopathy, and other associated major symptoms [2,3]. The few case

 $\mathbf{\Lambda}$ 

### PAAA

reports currently in the interature dedicated to oral clinical mannestations report mainly erosive lesions at the lingual level, erosive-erythematous crusted at the labial level [4]. The lingual lesions described involve the part adjacent to the lingual tip in correspondence of the midline, both at the dorsal level and at the ventral level. Multiple erosive lesions, are reported and in one case generalized lingual swelling associated with burning [5]. All patients described in the case reports were male, aged between 26 and 38 years, promiscuous, some of them with a previous clinical history of HIV or syphilis. In three of them the oral manifestations were the first ever to appear, while in two cases the oral lesions appeared at the same time as the genital ones [6].

In the latter case [6], a brush performed on the erosive-crusted labial lesions excluded the presence of HSV DNA, HZV DNA, and syphilis. The possibility of carrying out tests on suspicious lingual and labial lesions by oral pathologists who, on their first visit, find suspicious lesions on these patients, should be considered as a method of early diagnosis and therefore of containment of the epidemic. No data have been reported on the duration of oral manifestations and on the specific treatment of these lesions. Given the lack of specific therapeutic strategies for the management and effective treatment of the infection caused by this virus, we are looking for non-conventional therapies. Among these, due to the absence of side effects and the ease of execution, photodynamic therapy (PDT) stands out. PDT is based on the use of a non-toxic dye called photosensitizer, which is activated at a specific wavelength resulting in the production of reactive oxygen species (ROS), which cause irreversible damage to diseased cell structures without damaging healthy ones [7,8]. In the literature, a study performed a computational strategy to investigate the potential of PDT using propoly-benzofuran against Monkeypox virus demonstrating that PDT based on this natural photosensitizer can be proposed as an adjuvant treatment against this virus [9]. Furthermore, in the literature there is a case report of a man with active symptomatic smallpox virus infection with facial skin ulcerative lesions effectively treated with a combination of antimicrobial PDT and photobiomodulation therapy [10]. In this specific case, 0.01% methylene blue was used activated by a laser light at 660 nm wavelength perpendicularly and in contact mode [10].

**Conclusion:** given the lack of specific strategies for the management of oral monkeypox virus infections, current evidences in the literature suggest that PDT seems to be a promising therapeutic approach, also by virtue of the absence of side effects and the low therapeutic cost. Therefore, although more studies are needed in this regard, in the light of the results that have emerged.

# PAA.

The authors declare no competing interest.

# Authors' contributions

CC, MSM, GO conceptualization, data collection, data analysis, manuscript writing, editing. All authors made a substantive intellectual contribution, read and approved the final version of the manuscript and agreed to be accountable for all aspects of the work.

# Acknowledgements

One of the authors, C. C. performed their activity in the frame- work of the International Ph.D. in Innovation Sciences and Technologies at the University of Cagliari, Italy.

# References

- 1. Guarner J, Del Rio C, Malani PN. Monkeypox in 2022-What Clinicians Need to Know. JAMA. 2022 Jul 12;328(2):139-140. **PubMed** | **Google Scholar**
- 2. Mungmunpuntipantip R, Wiwanitkit V. Monkeypox Outbreak and Implications for Dental Practice. Int Dent J. 2022 Dec;72(6):879. **PubMed** | **Google Scholar**
- Tarín-Vicente EJ, Alemany A, Agud-Dios M, Ubals M, Suñer C, Antón A *et al.* Clinical presentation and virological assessment of confirmed human monkeypox virus cases in Spain: a prospective observational cohort study. Lancet. 2022 Aug 27;400(10353):661-669. PubMed | Google Scholar
- Gandhi P A, Patro SK, Sandeep M, Satapathy P, Shamim MA, Kumar V *et al.* Oral manifestation of the monkeypox virus: a systematic review and meta-analysis. EClinicalMedicine. 2023 Feb;56:101817. PubMed | Google Scholar
- 5. Ajmera KM, Goyal L, Pandit T, Pandit R. Monkeypox An emerging pandemic. IDCases. 2022 Jul 26;29:e01587. **PubMed** | **Google Scholar**

# PAM.

- 7. Casu C, Murgia MS, Orrù G, Scano A. Photodynamic therapy for the successful management of cyclosporine-related gum hypertrophy: A novel therapeutic option. J Public Health Res. 2022 Oct 6;11(4):2279903622111617. PubMed | Google Scholar
- Casu C, Orrù G, Scano A. Curcumin/H2O2 photodynamically activated: an antimicrobial time-response assessment against an MDR strain of Candida albicans. Eur Rev Med Pharmacol Sci. 2022 Dec;26(23):8841-8851. PubMed | Google Scholar
- Pourhajibagher M, Bahador A. Virtual screening and computational simulation analysis of antimicrobial photodynamic therapy using propolis-benzofuran A to control of Monkeypox. Photodiagnosis Photodyn Ther. 2023 Mar;41:103208.
  PubMed | Google Scholar
- Raffaele RM, Baldo ME, Santana GU, da Costa GP, Palma LF, Campos L. Phototherapies for the management of a large painful facial cutaneous lesion from human monkeypox infection. Photodiagnosis Photodyn Ther. 2023 Mar;41:103276. PubMed | Google Scholar



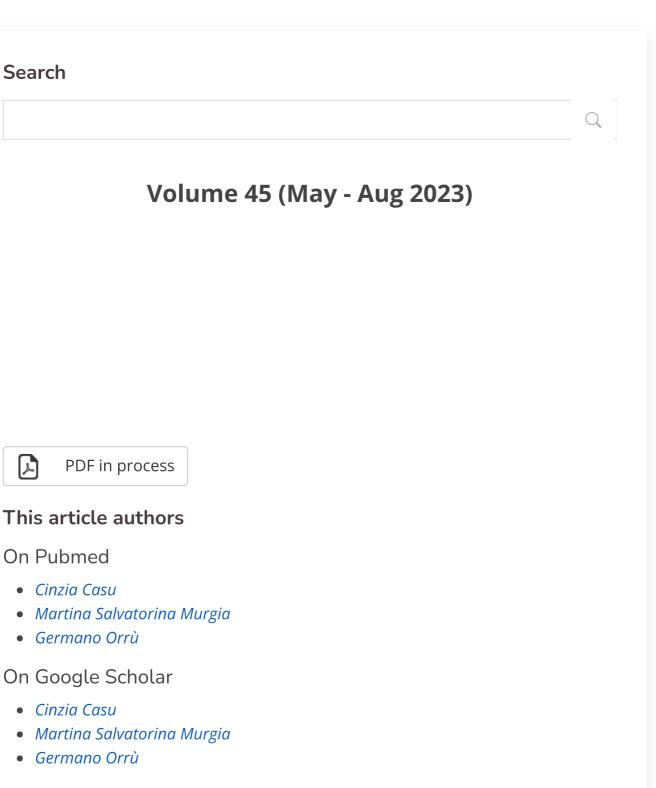

### Citation [Download]

#### Zotero

- $\bigcirc$  EndNote XML
- Reference Manager

Get citation

#### Navigate this article

To the editors of the Pan African Medical Journal

Competing interests

Authors contributions

Acknowledgements

References

#### Similar articles in

Google Scholar

### Key words

Monkeypox	Photodynamic therapy	Oral pathology
-----------	----------------------	----------------

#### **Article metrics**

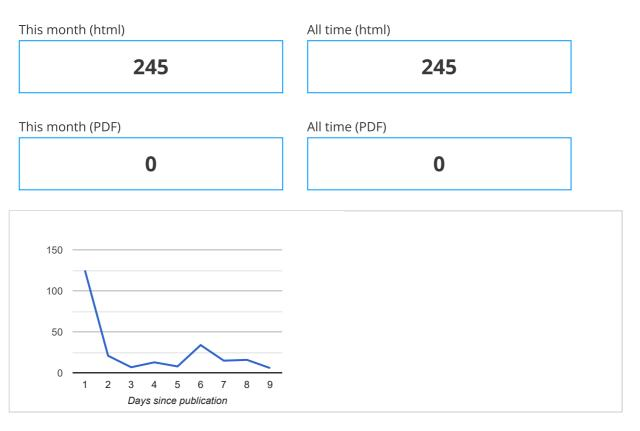

 $\uparrow$ 

Oral manifestations of monkeypox and potential tools for their management

Cinzia Casu et al., Pan Afr Med Jrnl, 2023

#### First confirmed case of Monkeypox in Adamawa State, Nigeria: a clinico-epidemiological case report

Emmanuel Pembi Sati Awang Saheed Olalekan Salaudeen Innocent Adoyi Agaba Semeeh Omoleke et al., Pan Afr Med Jrnl, 2022

First confirmed case of Monkeypox in Adamawa State, Nigeria: a clinico-epidemiological case report Emmanuel Pembi Sati Awang Saheed Olalekan Salaudeen Innocent Adoyi Agaba Semeeh Omoleke et al., Pan Afr Med Jrnl, 2022

Monkeypox presenting as supraglottitis in an immunocompromised patient Dora Amos et al., Case Rep, 2023

SARS-CoV-2 Omicron variant virus isolates are highly sensitive to interferon treatment Denisa Bojkova et al., Cell Discovery, 2022

A broader neutralizing antibody against all the current VOCs and VOIs targets unique epitope of SARS-CoV-2 RBD

Shuo Liu et al., Cell Discovery, 2022

An efficient papaya leaf distortion mosaic potyvirus vector for virus-induced gene silencing in papaya Decai Tuo et al., Horticulture Research, 2021

High throughput sequencing unravels tomato-pathogen interactions towards a sustainable plant breeding Maria Doroteia Campos et al., Horticulture Research, 2021

Powered by **TREND MD** 

I consent to the use of Google Analytics and related cookies across the TrendMD network (widget, website, blog). Learn more

Yes

No

#### **PlumX Metrics**

ፐ



#### study with cardio-nephrological monitoring

26 Jul 2023



Treatment expectation among patients with diabetes and hypertension in a tertiary hospital, Ekiti State, Southwest Nigeria: a cross-sectional study

26 Jul 2023



Health care seeking behaviours of pregnant women in rural Amhara, Ethiopia: a qualitative study of perceptions of pregnant women, community members, and health care providers

25 Jul 2023



Acral lentiginous melanoma with multiple bone metastasis: case report 24 Jul 2023



Supernumerary lacrimal puncta: case series and review of the literature 24 Jul 2023



Etude transversale du statut martial au cours de la grossesse à l'Hôpital Militaire d'Instruction Mohamed V, Rabat

24 Jul 2023

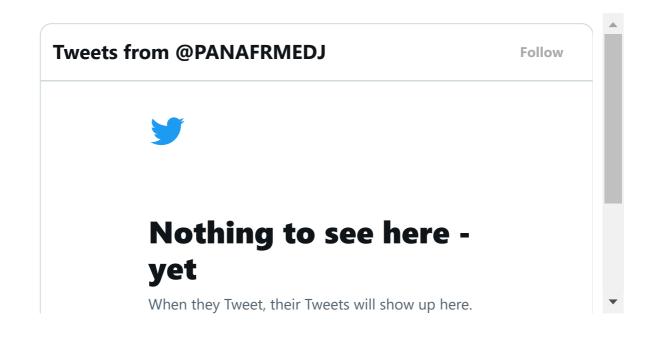

Authors' services

 $\uparrow$ 

VQ. CUSTOMIZE your conference registration page SEND INSTANT PARTICIPANTS UPDATES REGISTRATION te the 6 ABSTRACTS ORGANIZATION OF CONFERENCE and peer r (3)  $(\mathfrak{I})$ PRINT PRINTCUSTOMIZED conference **GENERATE THE CONFERENCE** ABSTRACTSBOOK

### About this article

The contents of this site is intended to professionals in the field or medicine, public health, and other professionals in the biomedical field. The PAMJ and associated products are from the Pan African Medical Center for Public Health Research and Information, a Non-governmental Organization (NGO) registered with the Kenya NGO Board.

All articles published in this journal are Open Access and distributed under the terms of the Creative Commons Attribution 4.0 International (CC BY 4.0).



For authors

Pan African Medical Journal

Copyright agreements

About PAMJ -Manuscript

# PAM.

PAMJ Blog

PAMJ Conference Proceedings

PAMJ Conference Management System

**PAMJ** Supplements

PAMJ Editorial staff



PAMJ - authors services

Recently in the PAMJ Blog product of the PAMJ Center for Public health Research and Information.

**Kenya:** 3rd Floor, Park Suite Building, Parkland Road, Nairobi. PoBox 38583-00100, tel: +254 (0)20-520-4356

**Cameroon:** Immeuble TechnoPark Essos, Yaounde, PoBox: 10020 Yaounde, tel: +237 (0)24-309-5880

**Uganda:** African Field Epidemiology network,Wings B & C, Ground Floor, Lugogo House, Plot 42, Lugogo Bypass, Kampala

Copyright © - Pan African Medical Journal - CEPHRI. 2023

Haraka Publishing Platform -(MMS V.2.5). Release date Jan 2018 - Customized for The Pan African Medical Journal

**For advertisers** Contact the PAMJ sales service. Download our latest mediakit.

sales-service@panafricanmed-journal.com





© Copyright Pan African Medical Journal. All Rights Reserved

🛩 f in