World Journal of Clinical Cases

World J Clin Cases 2019 October 6; 7(19): 2916-3167





Contents

Semimonthly Volume 7 Number 19 October 6, 2019

REVIEW

2916 DNA methylation detection methods used in colorectal cancer Zhan YX, Luo GH

ORIGINAL ARTICLE

Case Control Study

2930 Expression and predictive value of miR-489 and miR-21 in melanoma metastasis *Mo H, Guan J, Yuan ZC, Lin X, Wu ZJ, Liu B, He JL*

Observational Study

- 2942 Association of stiff-person syndrome with autoimmune endocrine diseases *Lee YY, Chen IW, Chen ST, Wang CC*
- 2953 Hyperthyroid heart disease in pregnancy: Retrospective analysis of a case series and review of the literature *Shan D, Bai Y, Chen QH, Wu YX, Chen Q, Hu YY*
- 2963 Changes of serum inflammatory factors and miR-145 expression in patients with osteoarthritis before and after treatment and their clinical value *Wang XZ, Li WX*

Prospective Study

2976 Immediate muscle strengthening by an end-effector type gait robot with reduced real-time use of leg muscles: A case series and review of literature *Hwang CH*

Randomized Clinical Trial

2986 Comparison of perceived pain and patients' satisfaction with traditional local anesthesia and single tooth anesthesia: A randomized clinical trial

Al-Obaida MI, Haider M, Hashim R, AlGheriri W, Celur SL, Al-Saleh SA, Al-Madi EM

SYSTEMATIC REVIEW

2995 Treatment of laryngopharyngeal reflux disease: A systematic review

Lechien JR, Mouawad F, Barillari MR, Nacci A, Khoddami SM, Enver N, Raghunandhan SK, Calvo-Henriquez C, Eun YG,

Saussez S

CASE REPORT

3012 Keratoconus in a patient with Alport syndrome: A case report *Moshirfar M, Skanchy DF, Gomez AT, Ronquillo YC, Buckner B, Hoopes PC*

World Journal of Clinical Cases

Volume 7 Number 19 October 6, 2019

3018 Successful multidisciplinary clinical approach and molecular characterization by whole transcriptome sequencing of a cardiac myxofibrosarcoma: A case report Saponara M, Indio V, Pizzi C, Serban ED, Urbini M, Astolfi A, Paolisso P, Suarez SM, Nannini M, Pacini D, Agostini V, Leone O, Ambrosini V, Tarantino G, Fanti S, Niro F, Buia F, Attinà D, Pantaleo MA 3027 Laparoscopic hysterectomy as optimal approach for 5400 grams uterus with associated polycythemia: A case report Macciò A, Chiappe G, Lavra F, Sanna E, Nieddu R, Madeddu C 3033 Malignant sweat gland tumor of breast arising in pre-existing benign tumor: A case report An JK, Woo JJ, Hong YO 3039 Bronchobiliary fistula after ramucirumab treatment for advanced gastric cancer: A case report Kim HB, Na YS, Lee HJ, Park SG 3047 Severe heterotopic ossification in a seronegative spondyloarthritis patient after cervical Bryan disc arthroplasty: A case report Huang CW, Tang CL, Pan HC, Tzeng CY, Tsou HK 3055 Underlying IgM heavy chain amyloidosis in treatment-refractory IgA nephropathy: A case report Wu HT, Wen YB, Ye W, Liu BY, Shen KN, Gao RT, Li MX 3062 Diagnosis of myocardial infarction with nonobstructive coronary arteries in a young man in the setting of acute myocardial infarction after endoscopic retrograde cholangiopancreatography: A case report Li D, Li Y, Wang X, Wu Y, Cui XY, Hu JQ, Li B, Lin Q 3069 Hemophagocytic lymphohistiocytosis complicated by polyserositis: A case report Zhu P, Ye Q, Li TH, Han T, Wang FM 3074 Hair regrowth following fecal microbiota transplantation in an elderly patient with alopecia areata: A case report and review of the literature Xie WR, Yang XY, Xia HHX, Wu LH, He XX 3082 How should congenital absence of cruciate ligaments be treated? A case report and literature review Lu R, Zhu DP, Chen N, Sun H, Li ZH, Cao XW 3090 Kaposi's sarcoma manifested as lower gastrointestinal bleeding in a HIV/HBV-co-infected liver cirrhosis patient: A case report Zhou QH, Guo YZ, Dai XH, Zhu B 3098 Primary renal synovial sarcoma: A case report Cai HJ, Cao N, Wang W, Kong FL, Sun XX, Huang B

Zhang Y, Chao JJ, Liu XF, Qin SK

3104

Contents

Type I neurofibromatosis with spindle cell sarcoma: A case report

World Journal of Clinical Cases umber 19 October 6, 2019

						V	olume	7	Νι

- 3111 Primary hypoparathyroidism accompanied by rhabdomyolysis induced by infection: A case report Ding LN, Wang Y, Tian J, Ye LF, Chen S, Wu SM, Shang WB
- 3120 Effects of combined rTMS and visual feedback on the rehabilitation of supernumerary phantom limbs in a patient with spinal cord injury: A case report Lu YS, Tong P, Guo TC, Ding XH, Zhang S, Zhang XJ
- 3126 Clear cell sarcoma of soft tissue in pleural cavity: A case report Chen YT, Yang Z, Li H, Ni CH

Contents

- 3132 Primary hyperparathyroidism in a woman with multiple tumors: A case report Hui CC, Zhang X, Sun JR, Deng DT
- 3138 Gastric adenocarcinoma mimicking a submucosal tumor: A case report Cheng XL, Liu H
- 3145 Hypereosinophilia, mastectomy, and nephrotic syndrome in a male patient: A case report Wu J, Li P, Chen Y, Yang XH, Lei MY, Zhao L
- 3153 Flapless immediate implant placement into fresh molar extraction socket using platelet-rich fibrin: A case

Sun XL, Mudalal M, Qi ML, Sun Y, Du LY, Wang ZQ, Zhou YM

3160 Advanced primary amelanotic malignant melanoma of the esophagus: A case report Zhang RX, Li YY, Liu CJ, Wang WN, Cao Y, Bai YH, Zhang TJ

Contents

World Journal of Clinical Cases

Volume 7 Number 19 October 6, 2019

ABOUT COVER

Editorial Board Member of World Journal of Clinical Cases, Enver Zerem, MD, PhD, Professor, Department of Medical Science, Academy of Sciences and Arts of Bosnia and Herzegovina, University Clinical Centre Tuzla, Tuzla 75000, Bosnia and Herzegovina

AIMS AND SCOPE

The primary aim of World Journal of Clinical Cases (WJCC, World J Clin Cases) is to provide scholars and readers from various fields of clinical medicine with a platform to publish high-quality clinical research articles and communicate their research findings online.

WICC mainly publishes case reports, case series, and articles reporting research results and findings obtained in the field of clinical medicine and covering a wide range of topics including diagnostic, therapeutic, and preventive modalities.

INDEXING/ABSTRACTING

The WJCC is now indexed in PubMed, PubMed Central, Science Citation Index Expanded (also known as SciSearch®), and Journal Citation Reports/Science Edition. The 2019 Edition of Journal Citation Reports cites the 2018 impact factor for WJCC as 1.153 (5-year impact factor: N/A), ranking WJCC as 99 among 160 journals in Medicine, General and Internal (quartile in category Q3).

RESPONSIBLE EDITORS FOR THIS ISSUE

Responsible Electronic Editor: Yan-Xia Xing

Proofing Production Department Director: Xiang Li

NAME OF JOURNAL

World Journal of Clinical Cases

ISSN 2307-8960 (online)

LAUNCH DATE

April 16, 2013

FREQUENCY

Semimonthly

EDITORS-IN-CHIEF

Dennis A Bloomfield, Bao-Gan Peng, Sandro Vento

EDITORIAL BOARD MEMBERS

https://www.wjgnet.com/2307-8960/editorialboard.htm

EDITORIAL OFFICE

Jin-Lei Wang, Director

PUBLICATION DATE

October 6, 2019

COPYRIGHT

© 2019 Baishideng Publishing Group Inc

INSTRUCTIONS TO AUTHORS

https://www.wjgnet.com/bpg/gerinfo/204

GUIDELINES FOR ETHICS DOCUMENTS

https://www.wignet.com/bpg/GerInfo/287

GUIDELINES FOR NON-NATIVE SPEAKERS OF ENGLISH

https://www.wjgnet.com/bpg/gerinfo/240

PUBLICATION MISCONDUCT

https://www.wjgnet.com/bpg/gerinfo/208

ARTICLE PROCESSING CHARGE

https://www.wjgnet.com/bpg/gerinfo/242

STEPS FOR SUBMITTING MANUSCRIPTS

https://www.wjgnet.com/bpg/GerInfo/239

ONLINE SUBMISSION

https://www.f6publishing.com

© 2019 Baishideng Publishing Group Inc. All rights reserved. 7041 Koll Center Parkway, Suite 160, Pleasanton, CA 94566, USA E-mail: bpgoffice@wjgnet.com https://www.wjgnet.com



Submit a Manuscript: https://www.f6publishing.com

World J Clin Cases 2019 October 6; 7(19): 3027-3032

DOI: 10.12998/wjcc.v7.i19.3027 ISSN 2307-8960 (online)

CASE REPORT

Laparoscopic hysterectomy as optimal approach for 5400 grams uterus with associated polycythemia: A case report

Antonio Macciò, Giacomo Chiappe, Fabrizio Lavra, Elisabetta Sanna, Romualdo Nieddu, Clelia Madeddu

ORCID number: Antonio Macciò (0000-0003-0577-7217); Giacomo Chiappe (0000-0002-8886-4537); Fabrizio Lavra (0000-0001-7881-7895); Elisabetta Sanna (0000-0002-6680-5560); Romualdo Nieddu (0000-0002-1064-5035); Clelia Madeddu (0000-0001-8940-6987).

Author contributions: Macciò A was responsible for the case management, the approach design, the manuscript writing and the revision of the manuscript for important intellectual content; Macciò A, Chiappe G, Lavra F, Sanna E, Nieddu R were the patient's surgeons, were involved in the direct patient care, reviewed the literature and contributed to manuscript drafting and reviewing; Macciò A, Sanna E, Madeddu C analyzed and interpreted the imaging findings; Madeddu C performed the laboratory analysis, reviewed the literature and drafted and revised the manuscript; all authors issued final approval for the version to be submitted.

Informed consent statement:

Informed written consent was obtained from the patient for publication of this report and any accompanying images.

Conflict-of-interest statement: The authors declare that they have no conflict of interest

CARE Checklist (2016) statement: The authors have read the CARE Checklist (2013), and the manuscript was prepared and revised according to the CARE Checklist (2016).

Antonio Macciò, Giacomo Chiappe, Fabrizio Lavra, Elisabetta Sanna, Romualdo Nieddu, Department of Gynecologic Oncology, Azienda Ospedaliera Brotzu, Cagliari 09100, Italy

Clelia Madeddu, Department of Medical Sciences and Public Health, Medical Oncology Unit, University of Cagliari, Cagliari 09042, Italy

Corresponding author: Antonio Macciò, MD, Chief Doctor, Department of Gynecologic Oncology, Azienda Ospedaliera Brotzu, Via Jenner, Cagliari 09100, Italy. clelia.madeddu@tiscali.it

Telephone: +39-70-6754228

Abstract

BACKGROUND

Uterine myomas are the most common benign gynecological soft tissue tumors in women but polycythemia associated with these tumors is rare. Polycythemia is significantly associated with risk of venous thromboembolism (VTE), which is further increased in case of a large pelvic mass and obesity. Here we report the surgical challenges in the case of an obese patient with a giant fibromatous uterus and associated polycythemia.

CASE SUMMARY

A 42-year-old obese woman was referred to our department for treatment for a huge fibromatous uterus. She suffered of pelvic pressure and abdominal distension and reported severe dyspnea from several months. Laboratory analyses including hemoglobin (Hb) 19.2 g/dL and hematocrit (Hct) 59.7% were indicative of polycythemia. Arterial blood gas analysis showed arterial oxygen pressure (pO₂) of 81.5 mmHg. Abdominal computed tomography confirmed a giant fibromatous uterus measuring 28.2 cm × 17 cm × 25 cm. To reduce the thromboembolic risk, the patient underwent low molecular weight heparin, phlebotomy twice before surgery, and we opted for a laparoscopic hysterectomy. The uterus weighed 5400 g and the histology confirmed a diagnosis of leiomyoma. We did not find increased erythropoietin levels in the supernatant of the myomatous uterine tissue. There were no complications. On postoperative day 1, the Hb and the Hct levels normalized to 13.3 g/dL and 41.7%, respectively. Arterial blood gas analysis after surgery showed a pO2 of 144.7 mmHg. These results suggested the diagnosis of myomatous erythrocytosis syndrome. The patient was discharged on the second postoperative day in very good condition with no symptoms.

CONCLUSION

Open-Access: This article is an open-access article which was selected by an in-house editor and fully peer-reviewed by external reviewers. It is distributed in accordance with the Creative Commons Attribution Non Commercial (CC BY-NC 4.0) license, which permits others to distribute, remix, adapt, build upon this work non-commercially, and license their derivative works on different terms, provided the original work is properly cited and the use is non-commercial. See: http://creativecommons.org/licen ses/by-nc/4.0/

Manuscript source: Unsolicited manuscript

Received: May 7, 2019 Peer-review started: May 10, 2019 First decision: August 1, 2019 Revised: August 3, 2019 Accepted: August 20, 2019 Article in press: August 20, 2019 Published online: October 6, 2019

P-Reviewer: Daniilidis A S-Editor: Don Y

L-Editor: A E-Editor: Qi LL



We believe this is the first reported laparoscopic hysterectomy in a patient with a giant uterus, polycythemia and obesity. Multiple VTE risk factors warranted a laparoscopic approach.

Key words: Hysterectomy; Laparoscopy; Myoma; Myomatous erythrocytosis syndrome; Polycythemia, huge uterus; Total laparoscopic hysterectomy; Case report

@The Author(s) 2019. Published by Baishideng Publishing Group Inc. All rights reserved.

Core tip: Uterine myoma are rarely associated with polycythemia. Here we report the challenging case of an obese patient with a giant fibromatous uterus and associated polycythemia; these factors increased significantly the risk of venous thromboembolism. To reduce such risk, we opted for a laparoscopic hysterectomy, which was preceded by phlebotomy. Laparoscopy was successfully completed without complications. The uterus weighed 5400 g. After surgery the patient's hematological profile normalized. The final diagnosis was myomatous erythrocytosis syndrome (MES). To our knowledge, this is the first case of laparoscopic hysterectomy in an obese patient with a very large uterus and polycythemia due to MES.

Citation: Macciò A, Chiappe G, Lavra F, Sanna E, Nieddu R, Madeddu C. Laparoscopic hysterectomy as optimal approach for 5400 grams uterus with associated polycythemia: A case report. World J Clin Cases 2019; 7(19): 3027-3032

URL: https://www.wjgnet.com/2307-8960/full/v7/i19/3027.htm

DOI: https://dx.doi.org/10.12998/wjcc.v7.i19.3027

INTRODUCTION

Uterine myomas are the most common benign gynecological soft tissue tumors in women but polycythemia associated with these tumors is rare^[1-3]. In 1953 Thomson and Marson described the first patients with polycythemia linked to uterine myomas, in which tumor excision resulted in the cure of this hematological disorder^[4]. In 1957 Fleming $et \ al^{[5]}$ defined this condition as myomatous erythrocytosis syndrome (MES) when associated with polycythemia, a myomatous uterus, and a return to a normal hematological profile following hysterectomy or myomectomy.

Typically, secondary polycythemia is related to defective lung function, congenital heart disorder and tumors^[6]. In MES it is believed that polycythemia is strictly linked to the excessive production of erythropoietin (EPO) by the tumors^[7], but oxygenation disorders in the presence of a large abdomino-pelvic mass may also be the cause^[8]. Complications of polycythemia include a significantly increased risk of arterial and venous thromboembolism (VTE)[9] and pose a problem in the choice of surgical approach. In fact, in this syndrome the polycythemia is typically resolved with the removal of the tumor and therefore the choice of surgical approach is crucial in patient's management. It is also known that the surgery and the time of bed-rest and convalescence are associated with increased rates of VTE[10]. Here we discuss the case of an obese patient with a giant fibromatous uterus and polycythemia that raised challenges about the choice of surgical approach. In fact, it is known that both obesity and a large pelvic mass are common risk factors for venous thrombosis. The invasive venography or contrast-enhanced computed tomography have exactly showed that large uterine fibroids can constrict pelvic veins[11], and it is known that obesity further increases the thrombotic risk in all types of surgery[12].

To our knowledge this is the first described report of a laparoscopic hysterectomy performed in a patient with a giant uterus (5400 g), polycythemia and obesity.

CASE PRESENTATION

Chief complaints

A 42-year-old woman was referred to our department for treatment for a huge fibromatous uterus.

History of present illness



Her symptoms included pelvic pressure and abdominal distension and for several months' severe dyspnea.

Past medical history

Her medical history included a thyroidectomy for a thyroid cancer under treatment with L-thyroxine.

Personal and family history

The patient was gravida 0, para 0.

Physical examination

Her weight was 85 kg and height 156 cm (body mass index 35). At physical examination her abdomen appeared filled by a pelvic mass arriving at the xiphoid process.

Laboratory examinations

Laboratory analysis produced the following results: red blood cell count, 7.04 ×106/mm³; hemoglobin (Hb), 19.2 g/dL; hematocrit (Hct), 59.7%; white blood cell count, 9400/mm³; platelets 325/mm³; iron 47 mcg/dL; ferritin 14 mcg/L; transferrin 310 mg/dL; C-reactive protein 0.5 mg/dL (range ≤ 0.10 mg/dL); serum levels of EPO 45 mIU/mL (normal range: 0-29.0 mU/mL); Ca-125: 11.9 U/mL; Ca 19-9: 26 U/mL; Ca 15.3: 41 U/mL; and He4: 34.4 pmol/L. These results were in line with the diagnosis of polycythemia[13,14].

The arterial blood gas analysis showed arterial oxygen pressure (pO2) of 81.5 mmHg (pCO₂ 38.4 mmHg; Oxygen saturation, sO2 96.2%; Hct 61%; and total Hb 20.6 g/dL). The preoperative cytology of the endometrium was normal.

Imaging examinations

Preoperative abdominal and transvaginal ultrasound showed a huge fibromatous uterus. The abdominal CT scan (Figure 1 and Figure 2) confirmed a giant fibromatous uterus with important vascularization and inhomogeneous contrast enhancement, with clear limits and regular margins measuring 28.2 cm × 17 cm × 25 cm. The mass displaced the ileal loops upward and to the left.

FINAL DIAGNOSIS

These results suggested the diagnosis of polycythemia associated with a giant fibromatous uterus (MES).

TREATMENT

To reduce the thromboembolic risk in the perioperative period, the patient underwent treatment with low weight molecular heparin (enoxaparin 4000 UI/die), phlebotomy two times before surgery, and to further reduce this fearsome complication we opted for a laparoscopic hysterectomy approach (total laparoscopic hysterectomy, TLH). After the phlebotomies, the day of surgery, the patient's preoperative Hb and Hct values were reduced to 16.8 g/dL and 51.2%, respectively.

We performed the surgery with the patient under general anesthesia in the lithotomy position. We placed a nasogastric tube to reduce the risk of stomach distention and perforation. For better uterus manipulation, we utilized the ClearView® Uterine Manipulator-7 cm (Ethicon Endo-Surgery, Cincinnati, United States). A 12-mm trocar was placed exactly under the xiphoid process and a pneumoperitoneum of 10-14 mmHg was generated in a neutral position and kept for the whole duration of the surgery. Intra-abdominal view was obtained with a 10 mm, 0° telescope (Karl Storz, Tuttlingen, Germany). We placed two 5-mm trocars in the hypochondrium lateral to the rectus abdominis muscle, a third 12-mm trocar at the umbilicus and another 5 mm trocar in the suprapubic position. TLH was then carried out in a consolidated technique reported in detail in our previous manuscripts[15,16]. To perform all the procedures, we used the LigaSure™ (Medtronic; AutoSuture Co., Norwalk, CT) and the BiClamp[®] LAP forceps (ERBE GmbH, Tubingen, Germany). Once completed the extrafascial hysterectomy, we extracted the uterus through a very low transverse laparotomic incision of about 5 cm, utilizing a wound protector/retractor (Wound Edge Protector - 3M™ Steri-Drape™ 1073, Diegem, Belgium) to safeguard the cut site, and morcellated it using a cold blade scalpel outside to avoid spillage.

At the conclusion of surgery, following the suture of the accessory laparotomy, we

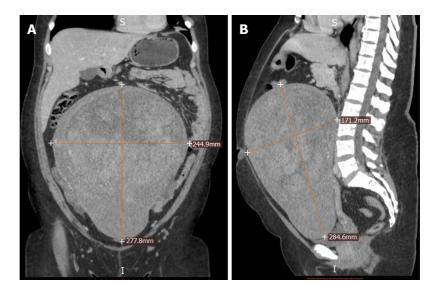

Figure 1 Preoperative computed tomography imaging. A, B: Coronal (A) and sagittal (B) scans of the huge myomatous uterus occupying the entire abdomen: The orange lines show its major diameters.

laparoscopically examine the abdominal cavity and washed it carefully to remove any possible residue. There were no complications; the operative time was approximately 220 min. Intraoperative blood loss was ≤ 10 ml. The arterial blood gas analysis after surgery showed a pO₂ of 144.7 mmHg (pCO₂ 40.4 mmHg; sO₂ 98.8; Hct 45%; tHb 15.4 g/dL).

OUTCOME AND FOLLOW-UP

The weight of the uterus was 5400 g. The histological examination confirmed the diagnosis of leiomyoma. In order to determine whether the uterine leiomyoma was producing EPO, 200 mg frozen samples of the myoma tissue were blended with 500 mL of lysis buffer including the tissue protein extraction reagent and protease inhibitor mixture (Thermo Scientific). The supernatant was gathered by centrifugation at 10000 x g for 5 min, and the EPO levels were analyzed by a human EPO enzymelinked immunosorbent assay (ELISA) (DRG Instruments GmbH, Marburg, Germany). A same size sample of myoma tissue from a patient without polycythemia was used as a control. The EPO level in the myomatous tissue of our patient was 1.5 mIU/mg, similar to the level found in the control sample (1 mIU/mg).

The patient's postoperative course was wonderful. On postoperative day 1, the Hb level had normalized to 13.3 g/dL, and the Hct level had fallen to 41.7%. The patient left the hospital on the second postoperative day in very good general status and with no symptoms.

Repeated blood analyses after 1 wk (Hb 12.6 g/dL, Hct 38.7%) and 4 mo (Hb 12.8 g/dL, Hct 40.6%), confirmed the normalization of the patient's hematological profile, so we were able to report the case in question as a MES.

DISCUSSION

Hysterectomy for uterine fibromatosis is the most common procedure in gynecologic surgery^[17]. Surgeons are increasingly employing laparoscopy for hysterectomy^[18]. However, the role of laparoscopy in the presence of giant uteri is still debated. Siedhoff et al[19] carried out a decision analysis comparing laparoscopic hysterectomy to abdominal hysterectomy for the treatment of the large uteri with supposed benign myomas, examining mortality, surgical complications, and quality of life. They demonstrated a decreased overall mortality associated with laparoscopic hysterectomy and morcellation compared to laparotomic approach. In particular, the laparoscopic group had lesser incidence of VTE (690 vs 840 per 100000) associated with reduced bedrest compared to the abdominal group^[19]. This evidence finds its emphasis in clinical conditions such as large uterine volume and obesity that predispose to VTE, and becomes even more important in rare conditions such as polycythemia associated with uterine fibromatosis, that further increase the risk. The

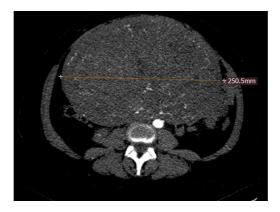

Figure 2 Preoperative computed tomography imaging. Axial scan of the huge myomatous uterus showing its diameter (orange line).

clinical case described here is the first relative to laparoscopic hysterectomy in a patient with MES and a giant fibromatous uterus (5400 g). The polycythemia associated with this clinical case and the possibility of an associated VTE strongly suggests the need for a careful choice of the hysterectomy procedure. There is no doubt that laparoscopic hysterectomy has certain advantages over abdominal hysterectomy in terms of less bed rest and convalescence time and should be considered the option of choice, especially in conditions predisposing to thromboembolism^[20]. The problem of the volume of the uterus still influences the choice of the most adequate surgical procedure, but this clinical case demonstrates once again that laparoscopic hysterectomy is feasible and free of side effects even in case of giant uterus[15,16].

Notably, this patient's polycythemia did not depend on uterine EPO production but was probably due to the excessive number of months in which the patient suffered dyspnea with a physiological obstacle to the oxygenation of the blood due to the large volume of the uterus.

CONCLUSION

This study highlights the need for careful screening so that women suffering from uterine fibromatosis are treated before this results in excessive uterine volume with potentially very severe related symptoms. Laparoscopic hysterectomy should be considered as the optimal surgical approach to reduce the risk of VTE, even in cases of very large uteri.

ACKNOWLEDGEMENTS

The authors thank Gianluigi Crabu for his technical assistance.

REFERENCES

- Blockeel C, De Beeck BO, Bourgain C, Amy JJ. Myomatous erythrocytosis syndrome. Natl Med J India 2005; 18: 247-249 [PMID: 16433138]
- LevGur M, Levie MD. The myomatous erythrocytosis syndrome: a review. Obstet Gynecol 1995; 86: 1026-1030 [PMID: 7501327 DOI: 10.1016/0029-7844(95)00292-Y]
- Mui J, Yang MMH, Cohen T, McDonald DI, Hunt H. More Than a Myoma: A Review of Myomatous Erythrocytosis Syndrome. J Obstet Gynaecol Can 2019 [PMID: 30904341 DOI: 10.1016/j.jogc.2018.12.025]
- Thomson AP, Marson FB. Polycythemia with fibroids. Lancet 1953; 262: 759-760 [DOI: 10.1016/S0140-6736(53)91456-1]
- Fleming AR, Markley JC. Polycythemia associated with uterine myomas. Am J Obstet Gynecol 1957; 74: 5 677-679 [PMID: 13458274 DOI: 10.1016/0002-9378(57)90528-8]
- Thiele J, Kvasnicka HM, Muehlhausen K, Walter S, Zankovich R, Diehl V. Polycythemia rubra vera versus secondary polycythemias. A clinicopathological evaluation of distinctive features in 199 patients. Pathol Res Pract 2001; 197: 77-84 [PMID: 11261821 DOI: 10.1078/0344-0338-5710013]
- $\textbf{Hertko EJ}. \ Polycythemia \ (erythrocytosis) \ associated \ uterine \ fibroids \ and \ apparent \ surgical \ cure. \ \textit{Am J}$ Med 1963; 34: 288-294 [PMID: 13954151 DOI: 10.1016/0002-9343(63)90064-0]
- Abdul Ghaffar NA, Ismail MP, Nik Mahmood NM, Daud K, Abu Dzarr GA. Huge uterine fibroid in a postmenopausal woman associated with polycythaemia: a case report. Maturitas 2008; 60: 177-179

- [PMID: 18482807 DOI: 10.1016/j.maturitas.2008.03.013]
- Gordeuk VR, Key NS, Prchal JT. Re-evaluation of hematocrit as a determinant of thrombotic risk in erythrocytosis. Haematologica 2019; 104: 653-658 [PMID: 30872370 DOI: 10.3324/haematol.2018.210732
- Moulder JK, Siedhoff MT, Till SR, Moll S. Management considerations for patients with uterine fibroids and concurrent venous thromboembolism. Curr Opin Obstet Gynecol 2016; 28: 329-335 [PMID: 27253238 DOI: 10.1097/GCO.0000000000000286]
- Lacharite-Roberge AS, Raza F, Bashir R, Dass CA, Moser GW, Auger WR, Toyoda Y, Forfia PR, Vaidya A. Case series of seven women with uterine fibroids associated with venous thromboembolism and chronic thromboembolic disease. Pulm Circ 2019; 9: 2045894018803873 [PMID: 30204062 DOI: 10.1177/20458940188038731
- Hunt BJ. Hemostasis at Extremes of Body Weight. Semin Thromb Hemost 2018; 44: 632-639 [PMID: 12 29986373 DOI: 10.1055/s-0038-1661385]
- Huber FL, Latshang TD, Goede JS, Bloch KE. Does venous blood gas analysis provide accurate estimates of hemoglobin oxygen affinity? Ann Hematol 2013; 92: 517-521 [PMID: 23307600 DOI:
- McMullin MFF, Mead AJ, Ali S, Cargo C, Chen F, Ewing J, Garg M, Godfrey A, Knapper S, McLornan 14 DP, Nangalia J, Sekhar M, Wadelin F, Harrison CN; British Society for Haematology Guideline. A guideline for the management of specific situations in polycythaemia vera and secondary erythrocytosis: A British Society for Haematology Guideline. Br J Haematol 2019; 184: 161-175 [PMID: 30426472 DOI:
- Macciò A, Kotsonis P, Lavra F, Chiappe G, Sanna D, Zamboni F, Madeddu C. Laparoscopic removal of a 15 very large uterus weighting 5320 g is feasible and safe: a case report. BMC Surg 2017; 17: 50 [PMID: 28472966 DOI: 10.1186/s12893-017-0248-4]
- Macciò A, Chiappe G, Kotsonis P, Nieddu R, Lavra F, Serra M, Onnis P, Sollai G, Zamboni F, Madeddu C. Surgical outcome and complications of total laparoscopic hysterectomy for very large myomatous uteri in relation to uterine weight: a prospective study in a continuous series of 461 procedures. Arch Gynecol Obstet 2016; 294: 525-531 [PMID: 27016346 DOI: 10.1007/s00404-016-4075-0]
- Wright JD, Herzog TJ, Tsui J, Ananth CV, Lewin SN, Lu YS, Neugut AI, Hershman DL. Nationwide trends in the performance of inpatient hysterectomy in the United States. Obstet Gynecol 2013; 122: 233-241 [PMID: 23969789 DOI: 10.1097/AOG.0b013e318299a6cf]
- Lee J, Jennings K, Borahay MA, Rodriguez AM, Kilic GS, Snyder RR, Patel PR. Trends in the national distribution of laparoscopic hysterectomies from 2003 to 2010. J Minim Invasive Gynecol 2014; 21: 656-661 [PMID: 24462854 DOI: 10.1016/j.jmig.2014.01.012]
- Siedhoff MT, Wheeler SB, Rutstein SE, Geller EJ, Doll KM, Wu JM, Clarke-Pearson DL, Laparoscopic hysterectomy with morcellation vs abdominal hysterectomy for presumed fibroid tumors in premenopausal women: a decision analysis. Am J Obstet Gynecol 2015; 212: 591.e1-591.e8 [PMID: 25817518 DOI:
- Qu H, Li Z, Zhai Z, Liu C, Wang S, Guo S, Zhang Z. Predicting of Venous Thromboembolism for Patients Undergoing Gynecological Surgery. Medicine (Baltimore) 2015; 94: e1653 [PMID: 26426660 DOI: 10.1097/MD.0000000000001653]



Published By Baishideng Publishing Group Inc 7041 Koll Center Parkway, Suite 160, Pleasanton, CA 94566, USA Telephone: +1-925-2238242

E-mail: bpgoffice@wjgnet.com
Help Desk:https://www.f6publishing.com/helpdesk
https://www.wjgnet.com

